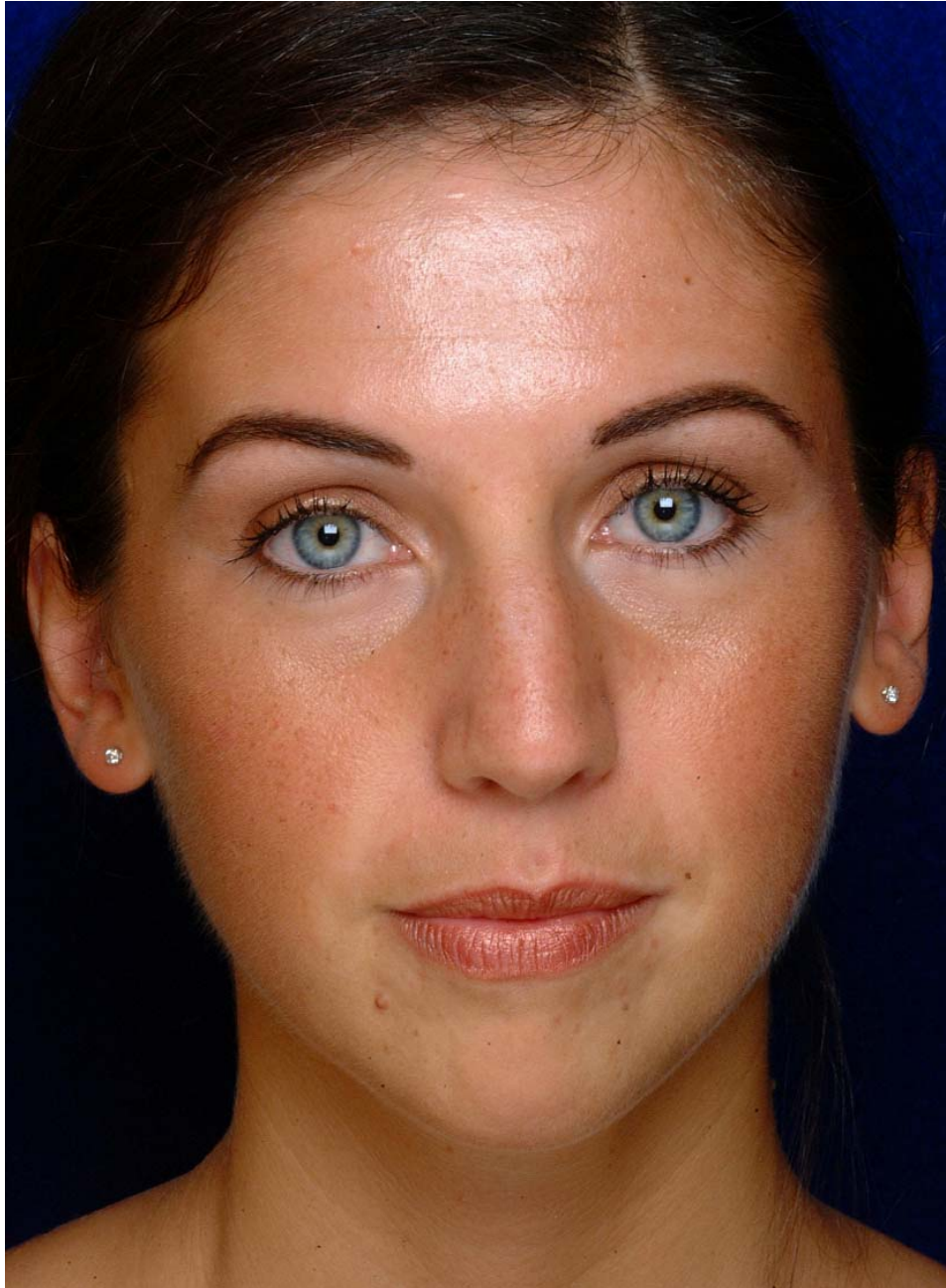
Clinical case n° 7
Fig. 7-01 frontal view



Clinical case n° 7
Fig. 7-02 frontal view



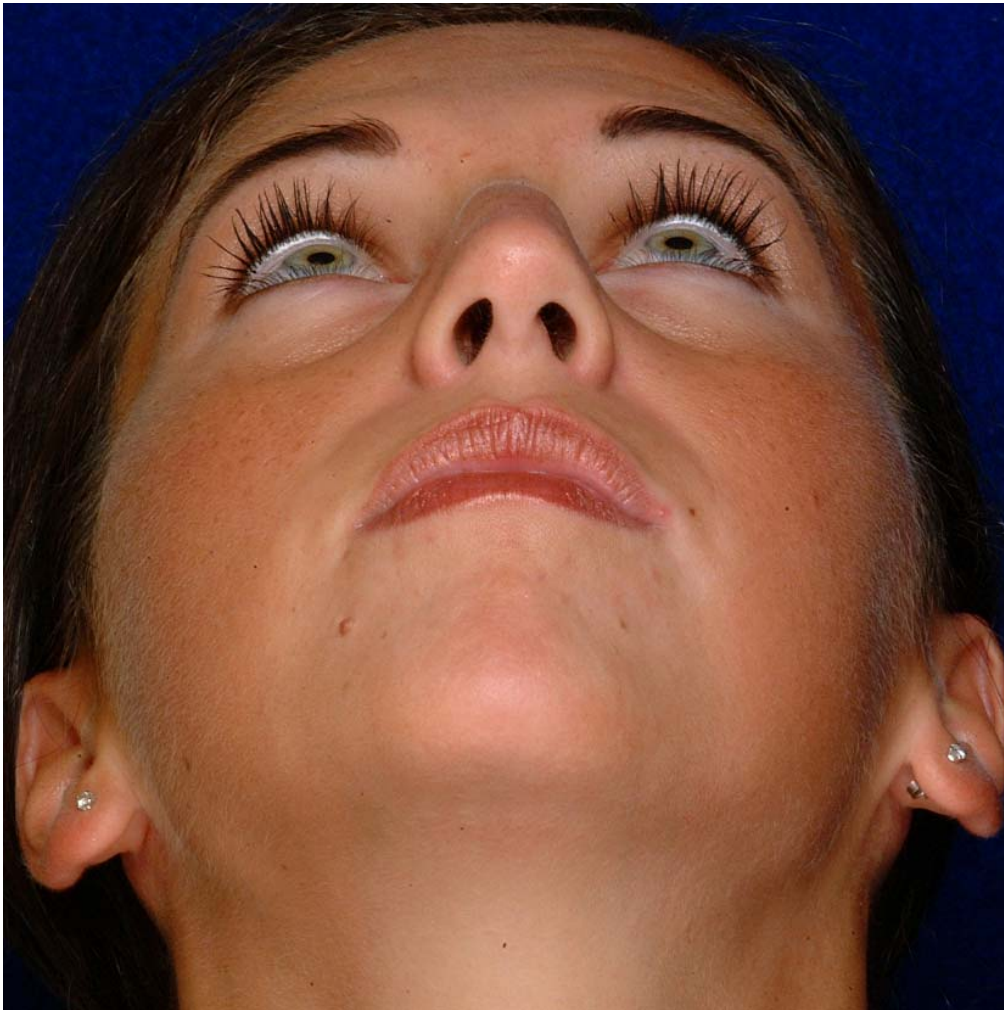

Clinical case n° 7
Fig. 7-03 basal view



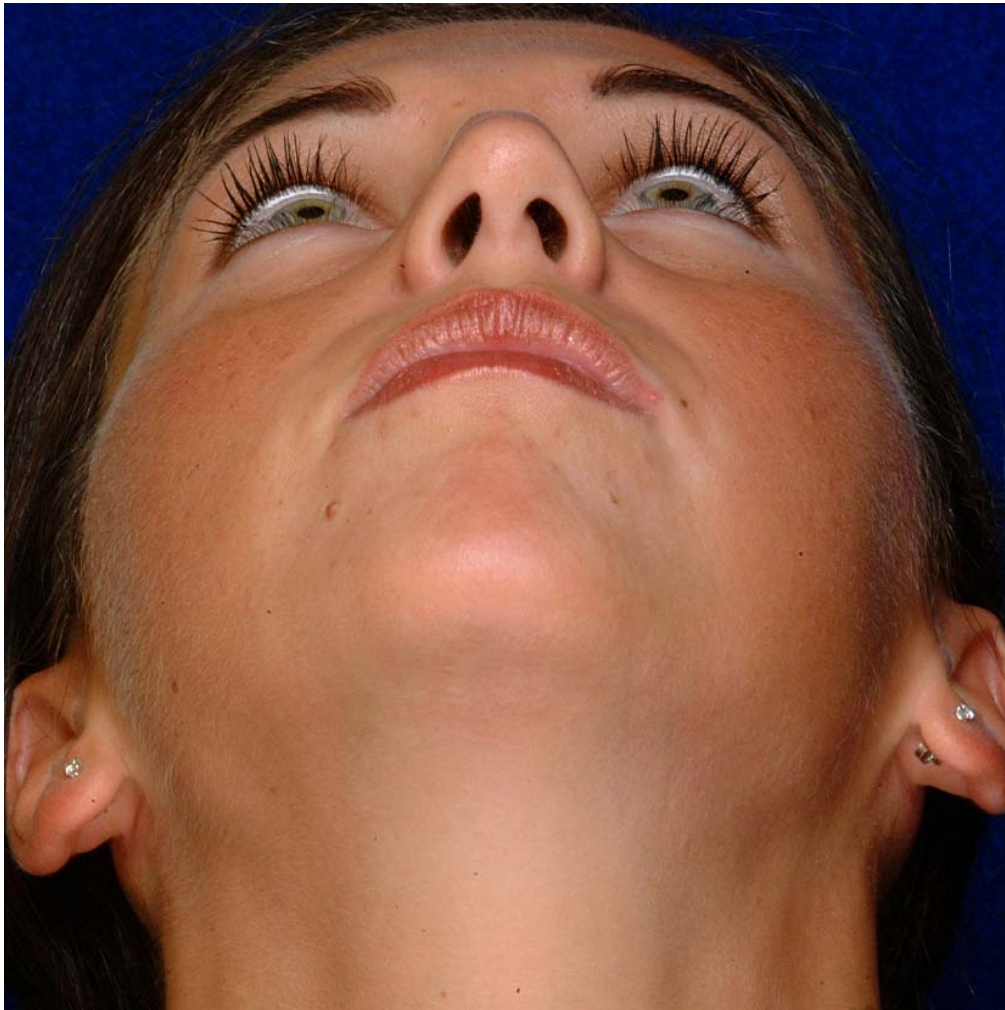

Clinical case n° 7
Fig. 7-04 basal view



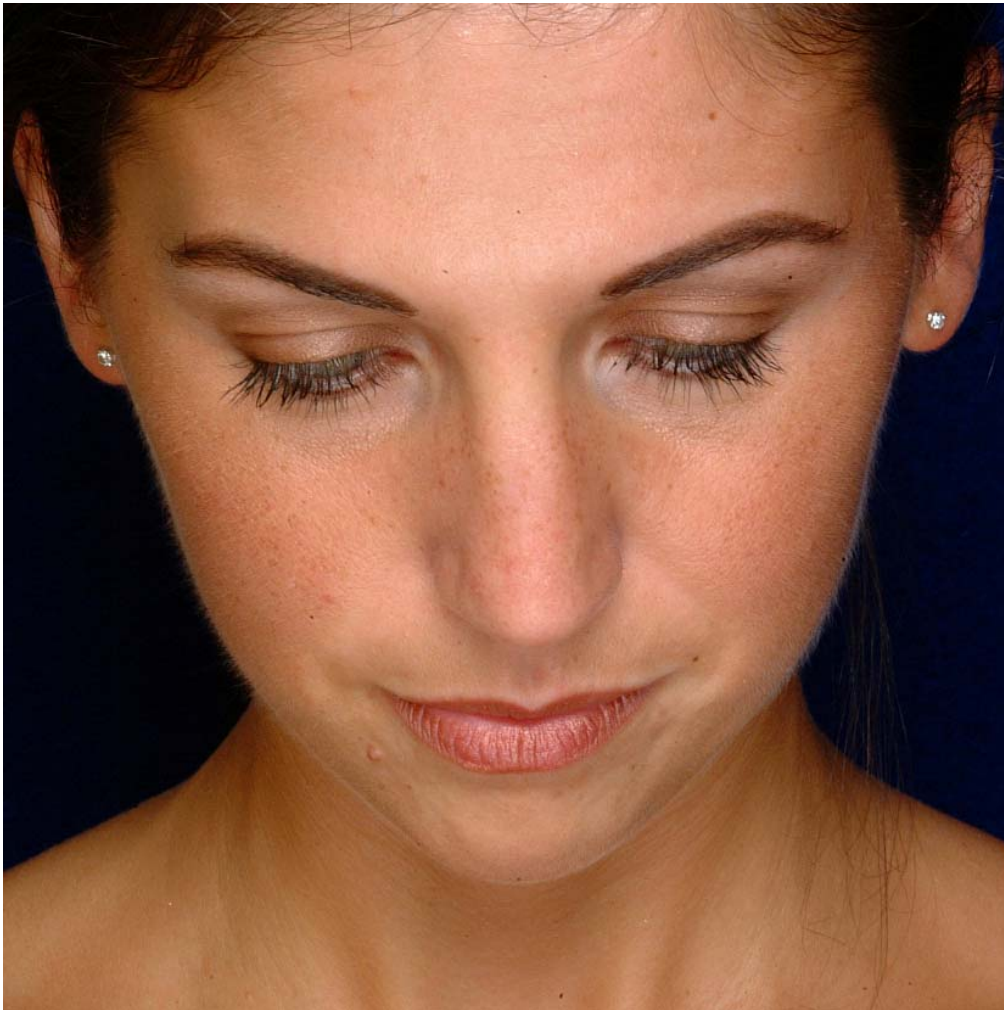

Clinical case n° 7
Fig. 7-05 face down view



Clinical case n° 7
Fig. 7-06 oblique right view



Clinical case n° 7
Fig. 7-07 oblique right view



Clinical case n° 7
Fig. 7-08 oblique right view



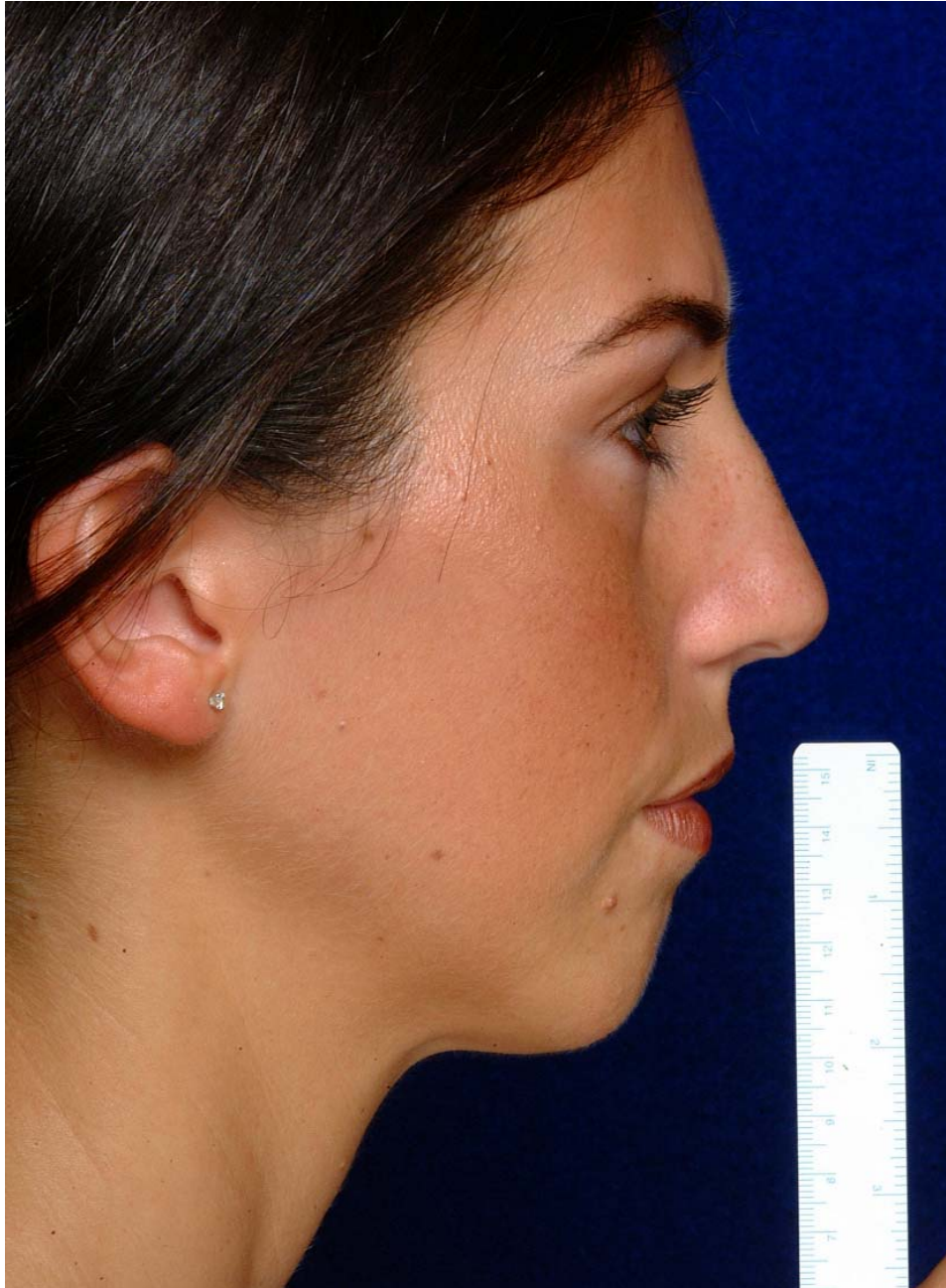

Clinical case n° 7
Fig. 7-09 profile right view



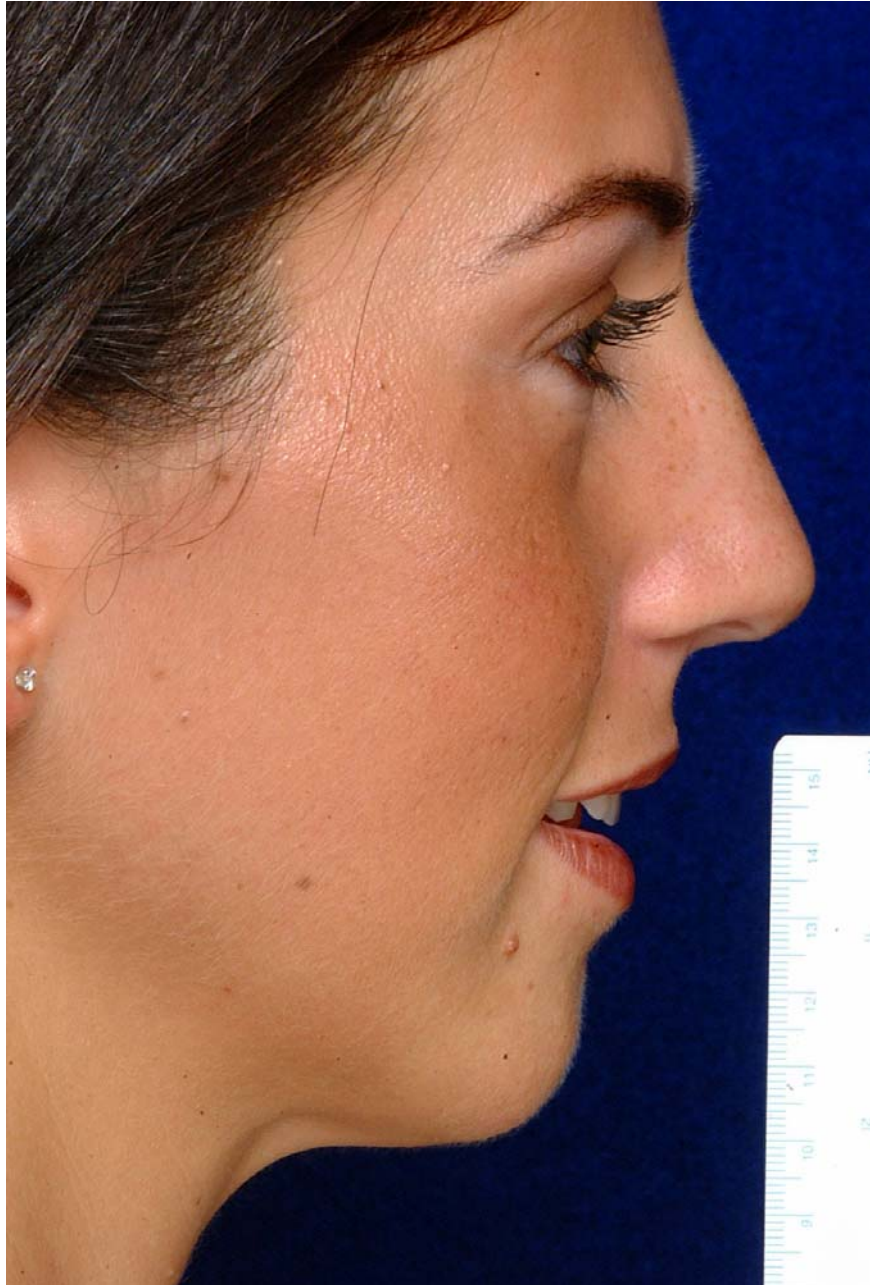

Clinical case n° 7
Fig. 7-10 profile right view



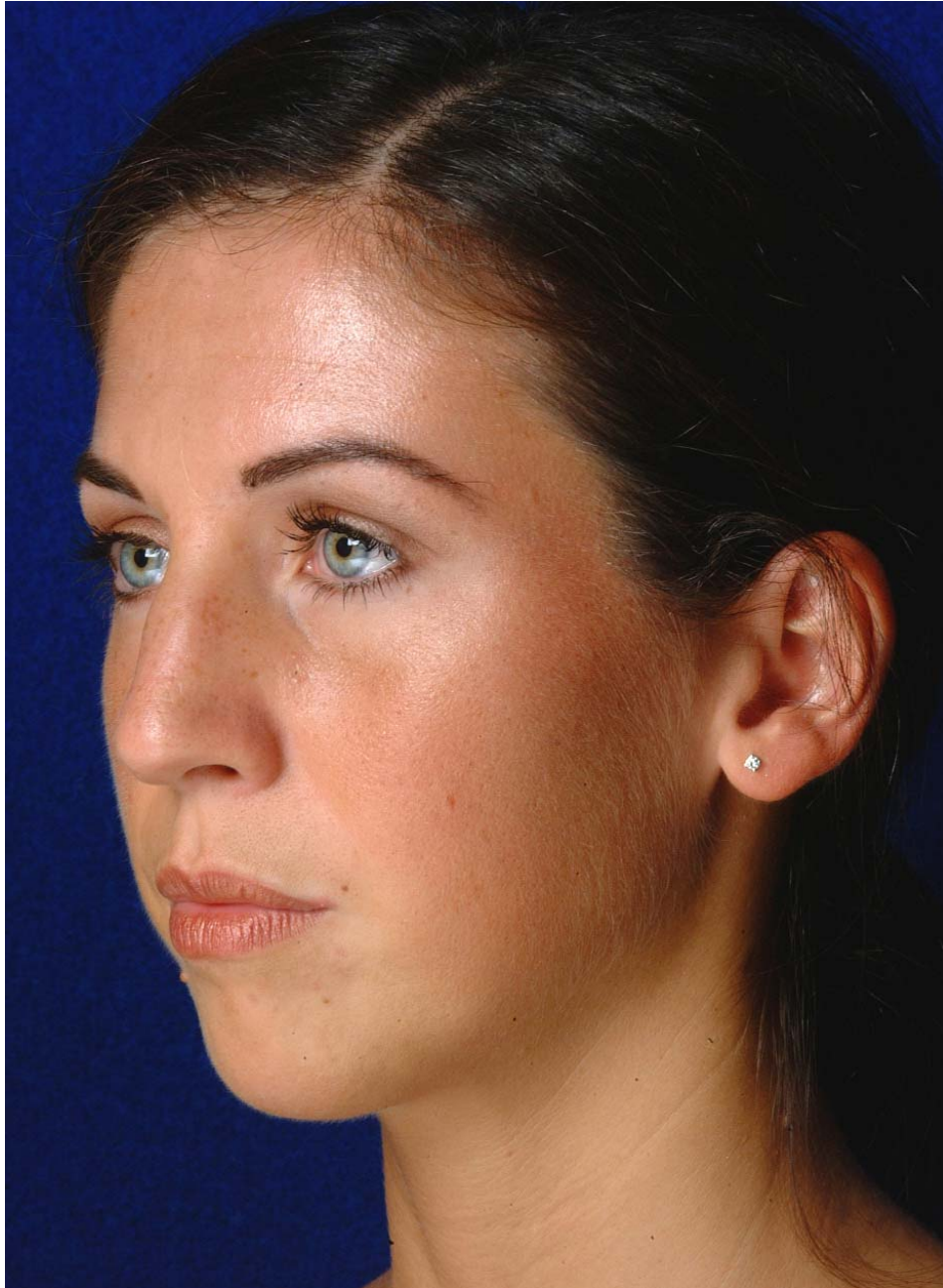

Clinical case n° 7
Fig. 7-11 frontal view



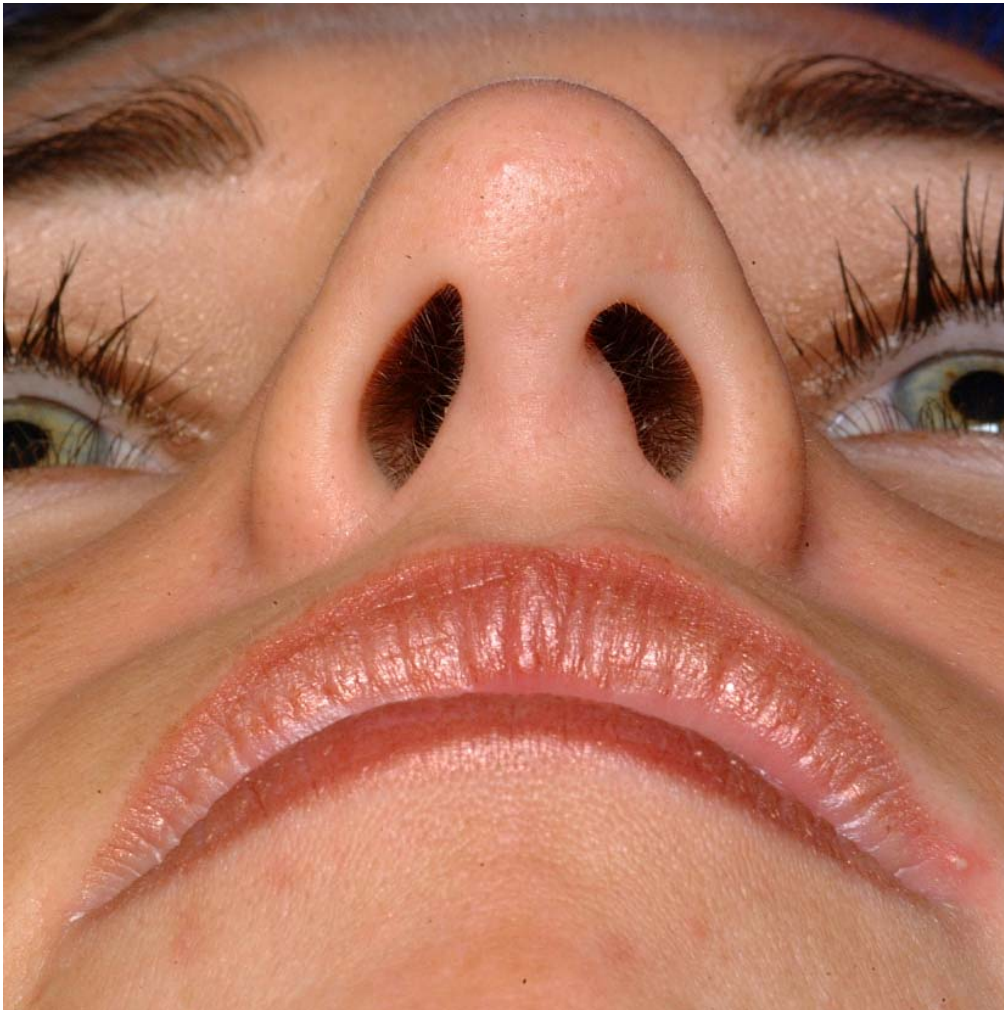

Clinical case n° 7
Fig. 7-12 nasal base view



Clinical case n° 7
Fig. 7-13 frontal while smiling